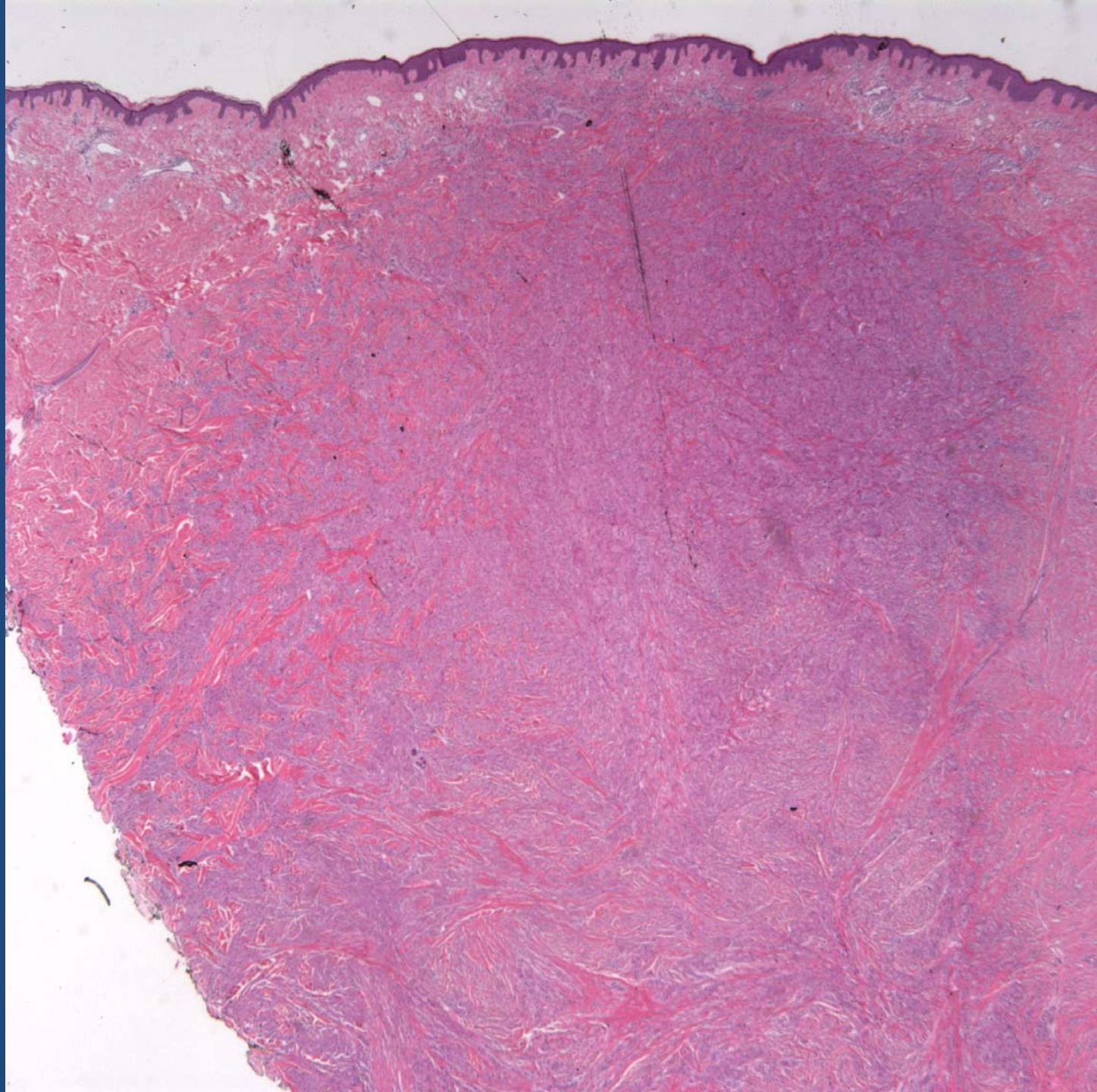
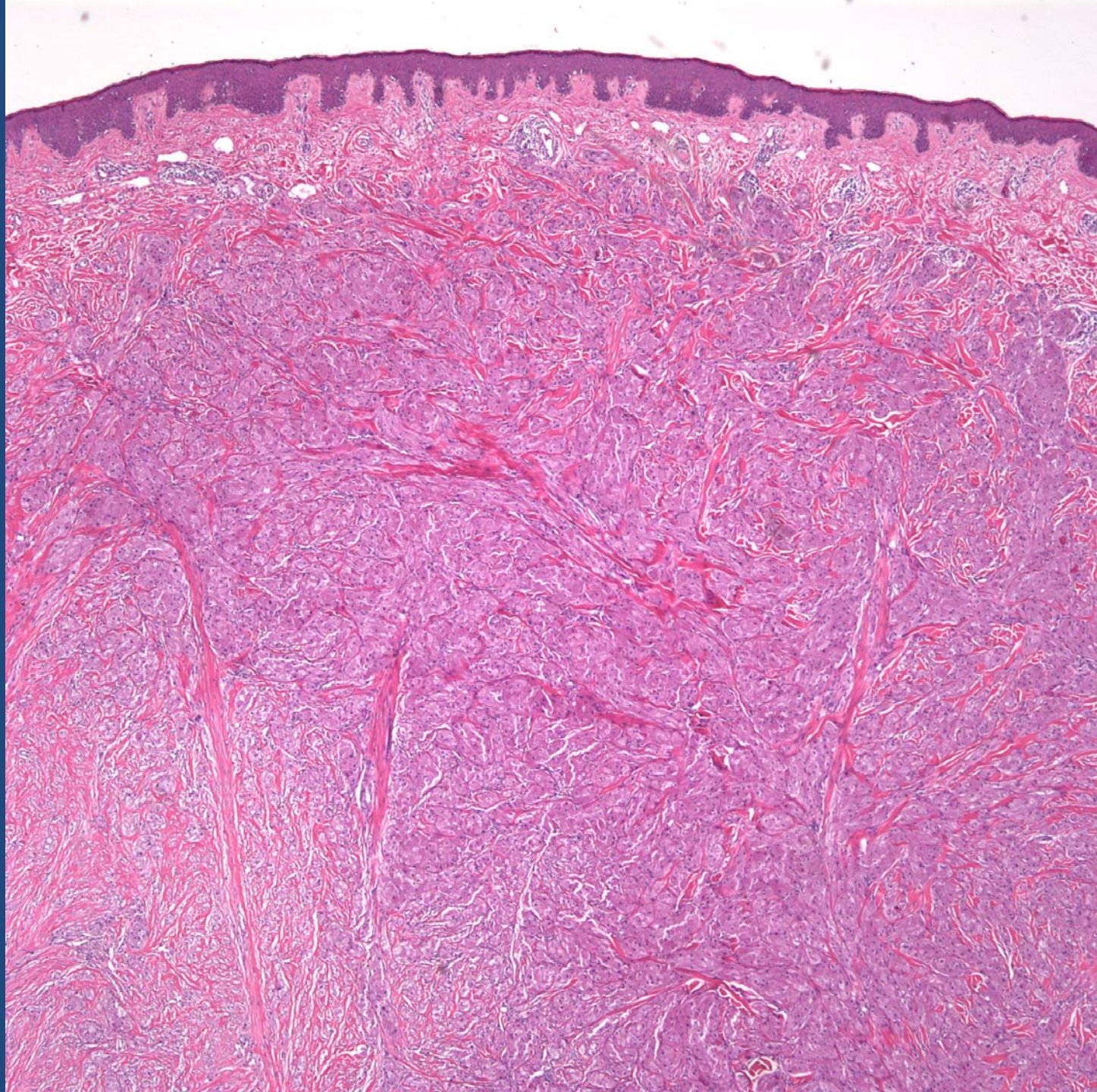
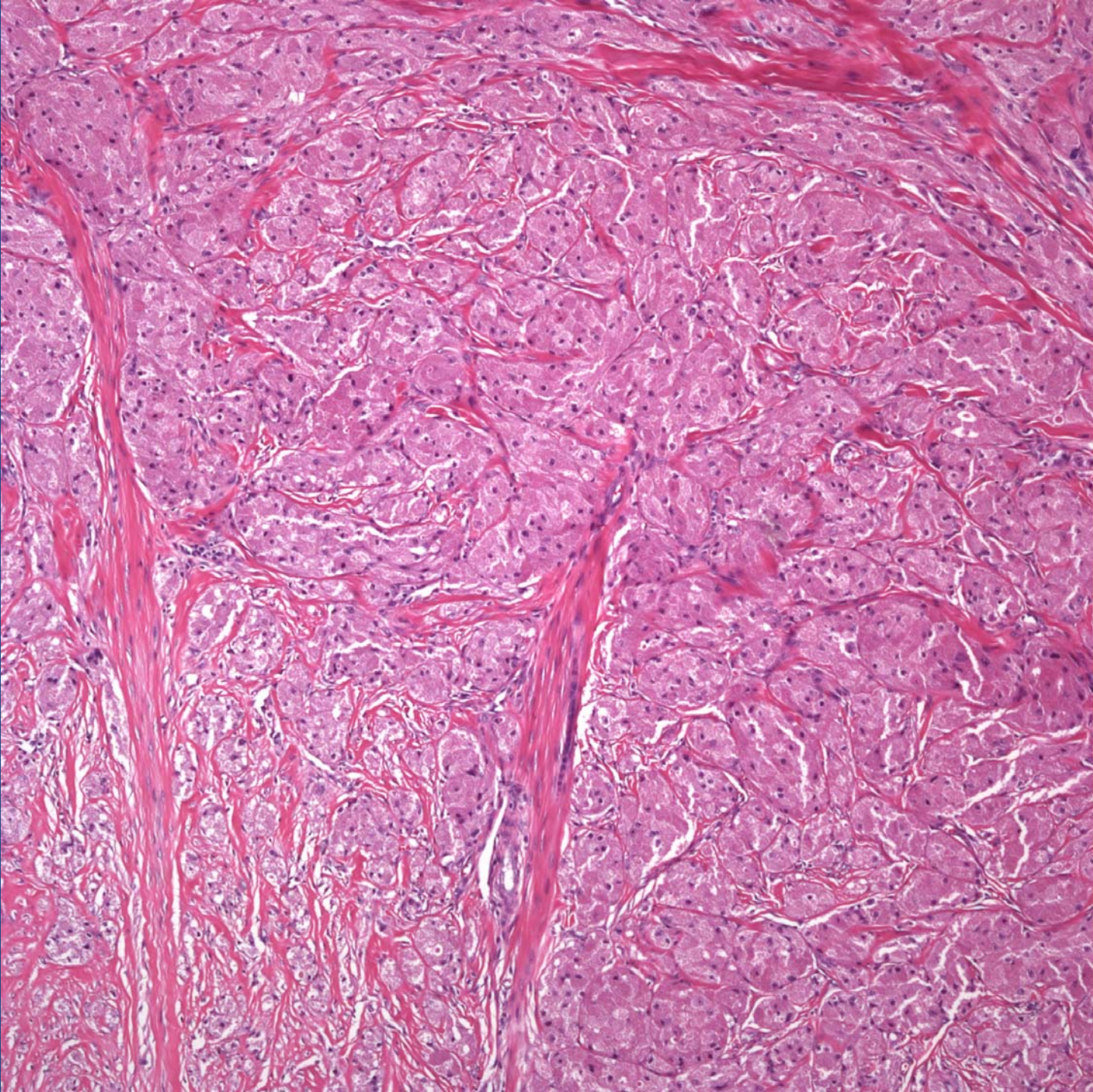
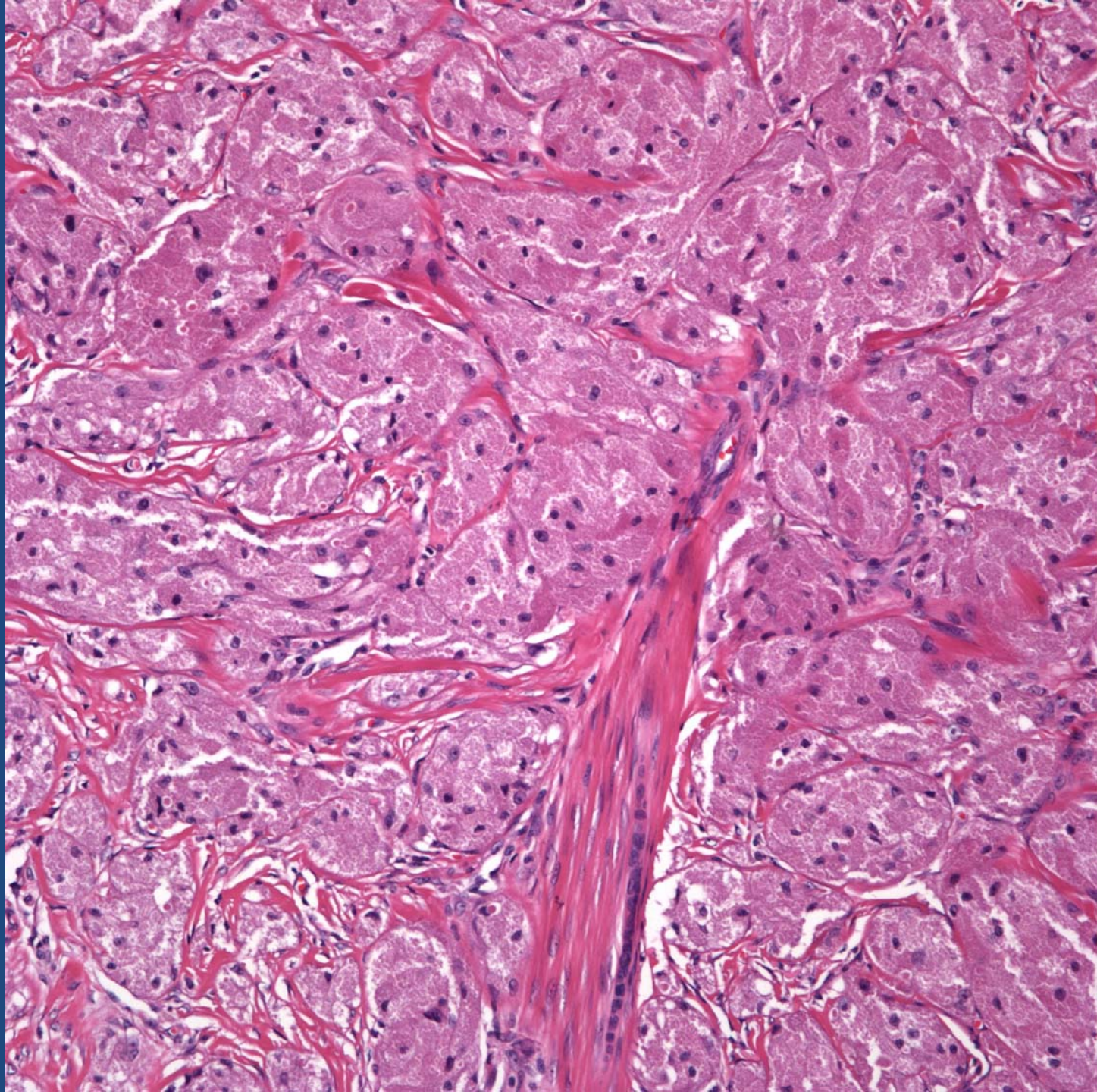
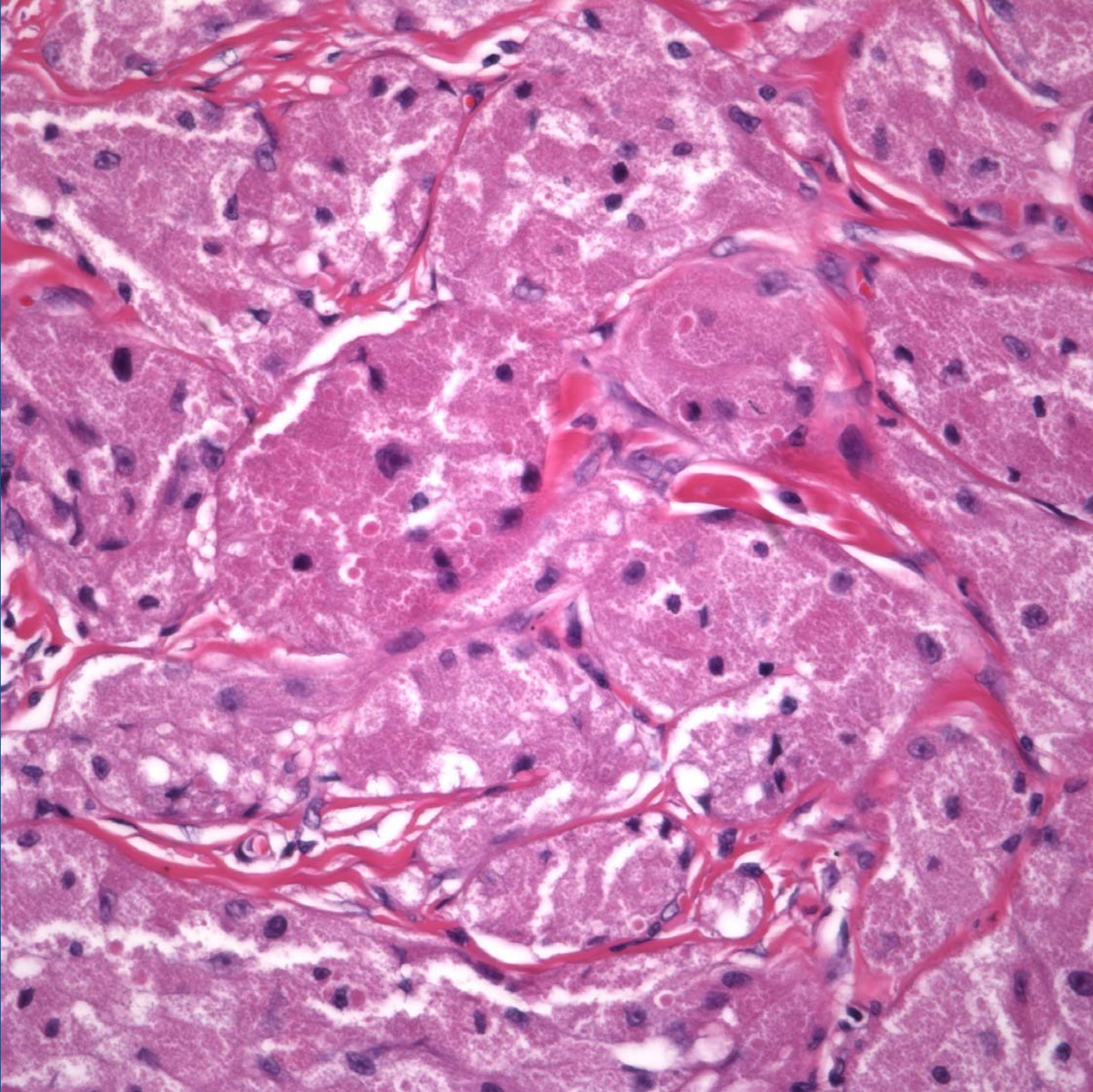


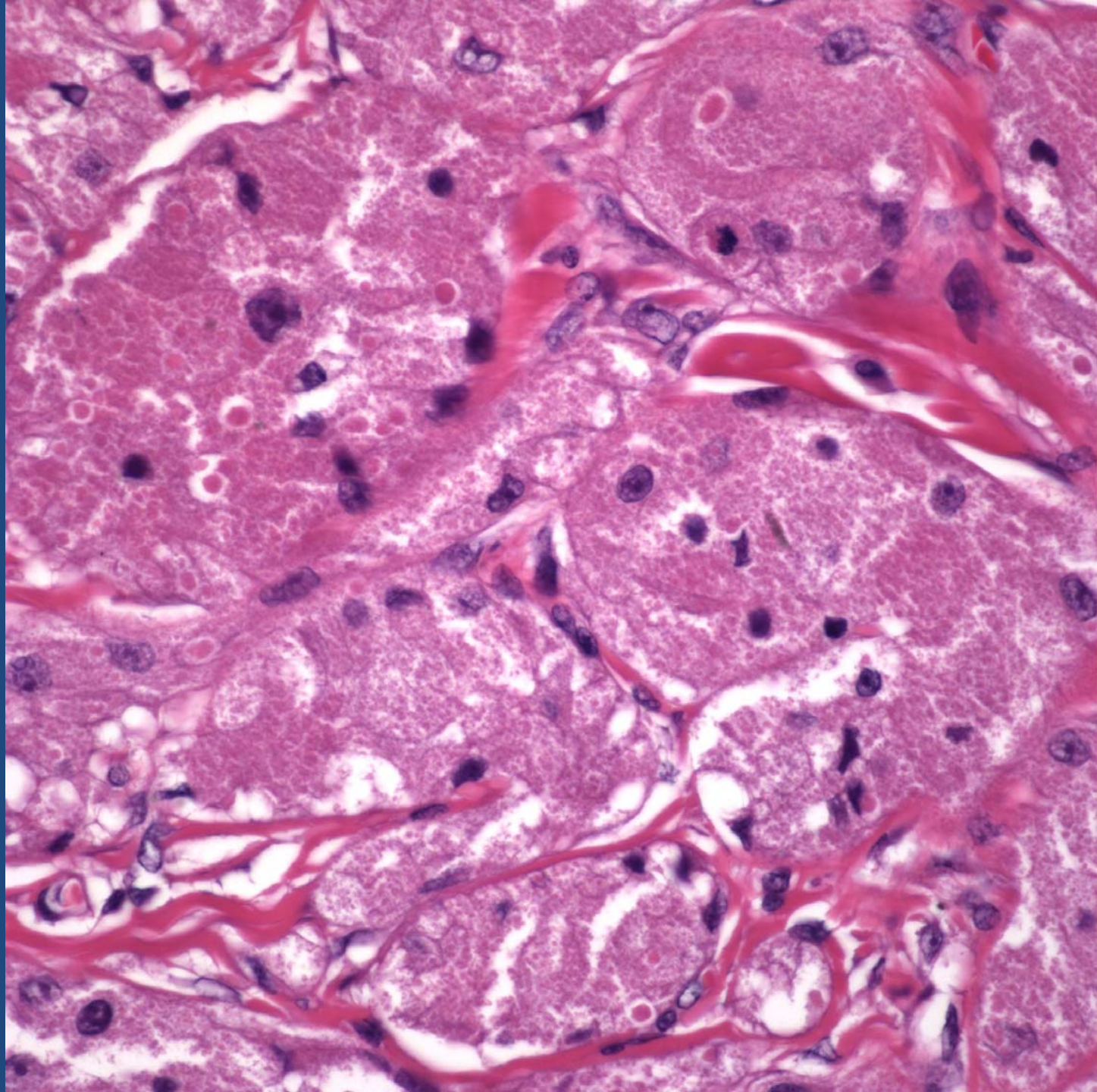


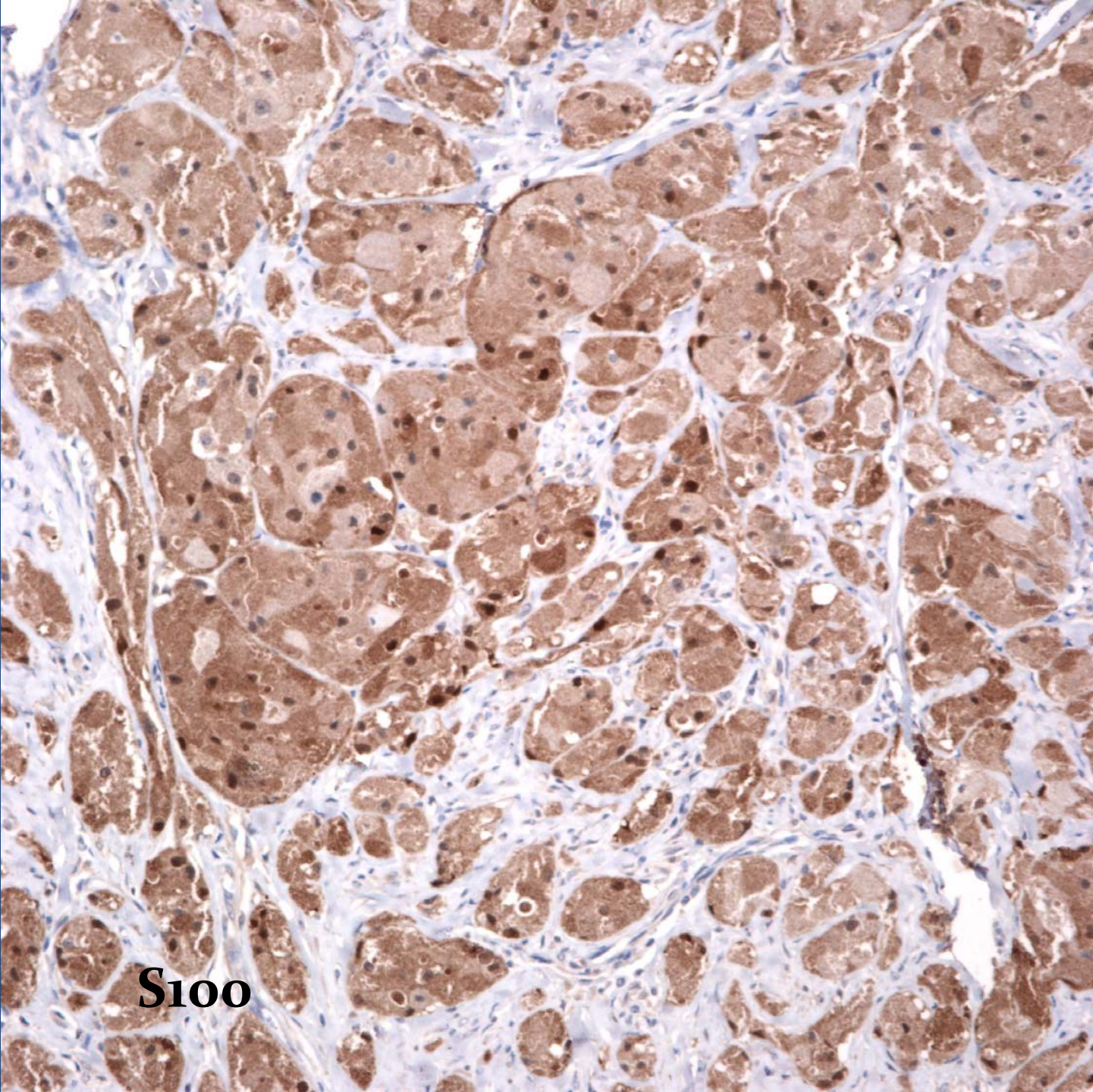








**S100**

# Granular Cell Tumor

# Pearls



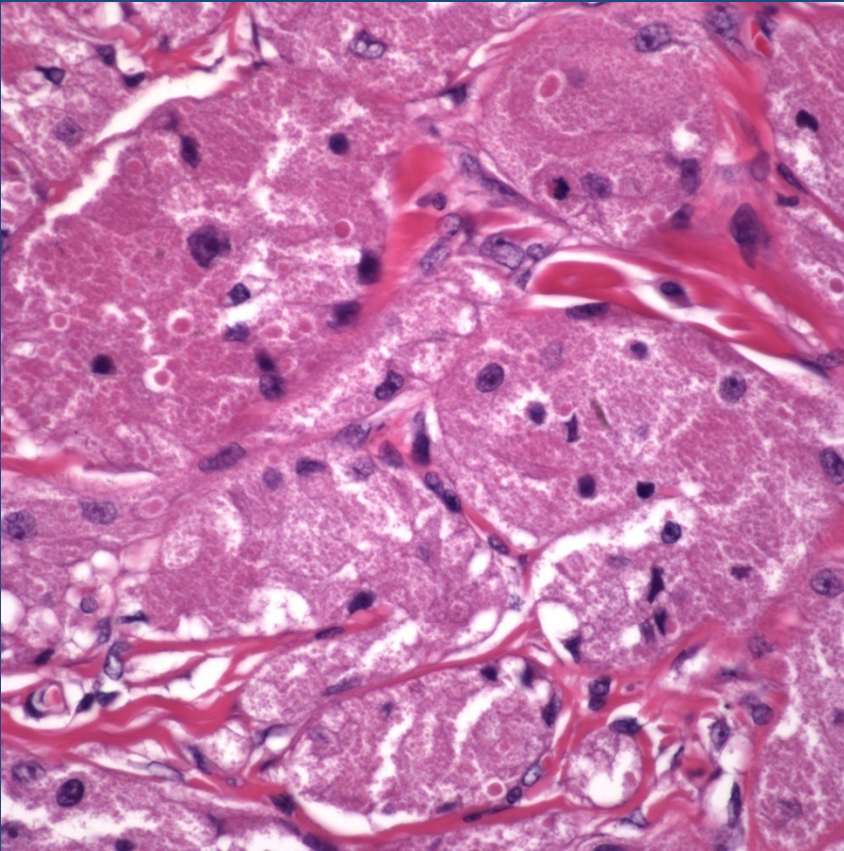

- Epithelioid cells with finely granular eosinophilic cytoplasm
- Epidermis may be hyperplastic (particularly mucosal surfaces)
- Bland nuclei
- Rare mitotic figures
- IHC to rule out granular cell melanoma, carcinoma